









Cutaneous Mixed Tumor (Chondroid Syringoma)

Pearls

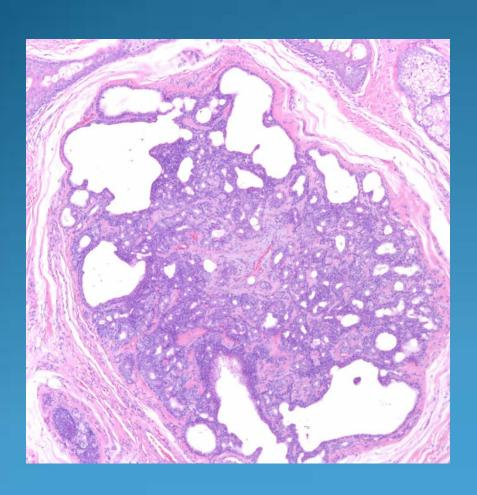

- Circumscribed dermal neoplasm with multiple cysts and glandular lumina
- Mixed eccrine and apocrine differentiation
- Some tumors may show myxoid and chondroid stroma